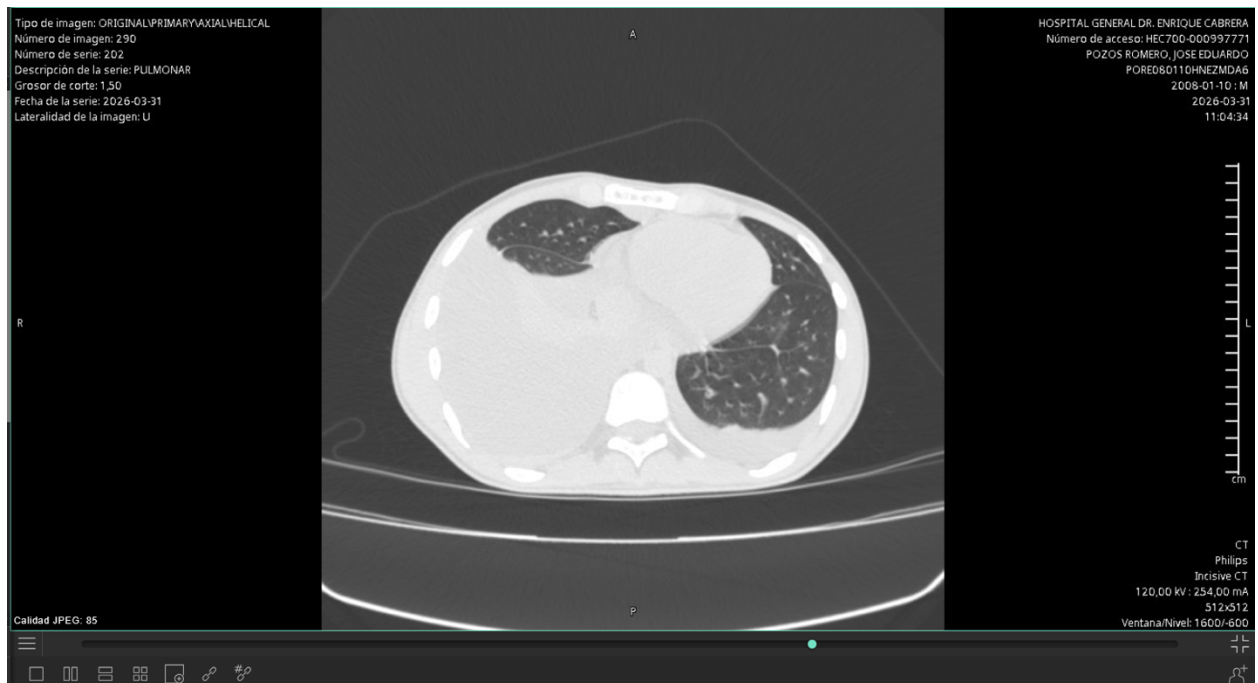
*Ilustración 1 TAC ventana pulmonar axial, observandose derrame pleural derecho*



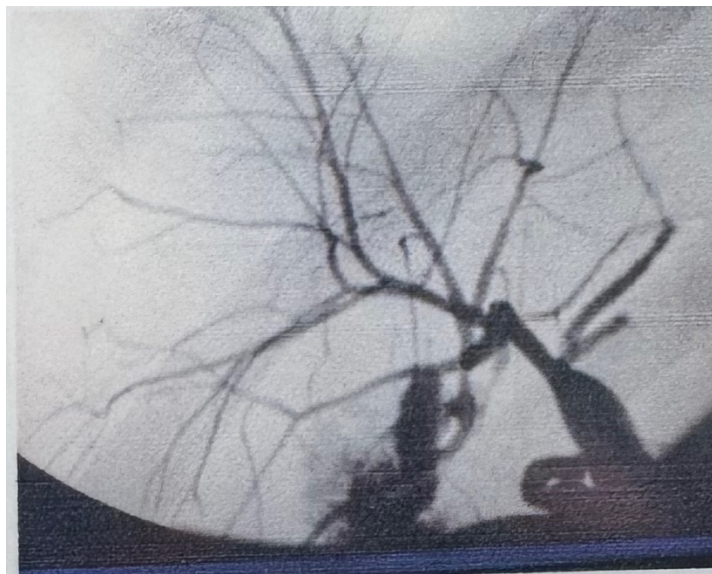

*Ilustración 2 Colangiografía por CPRE, fuga de segmento V*